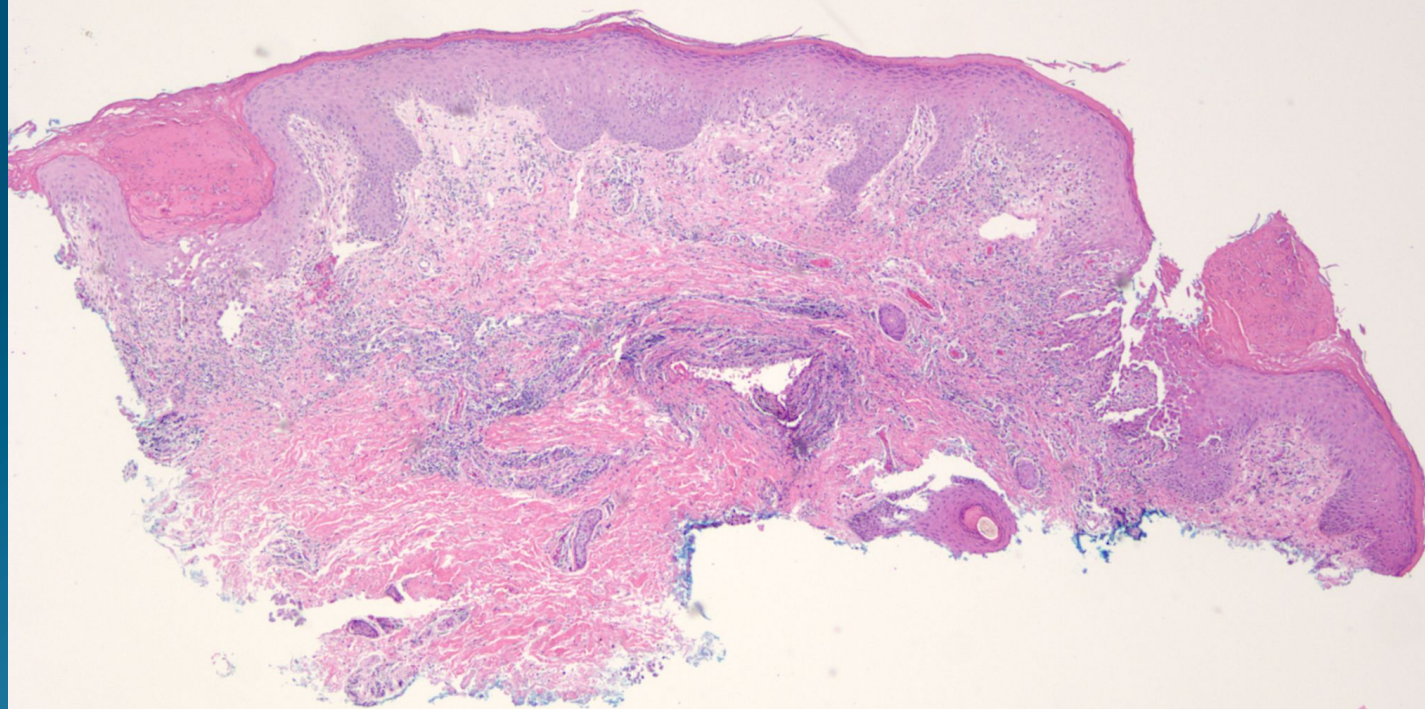
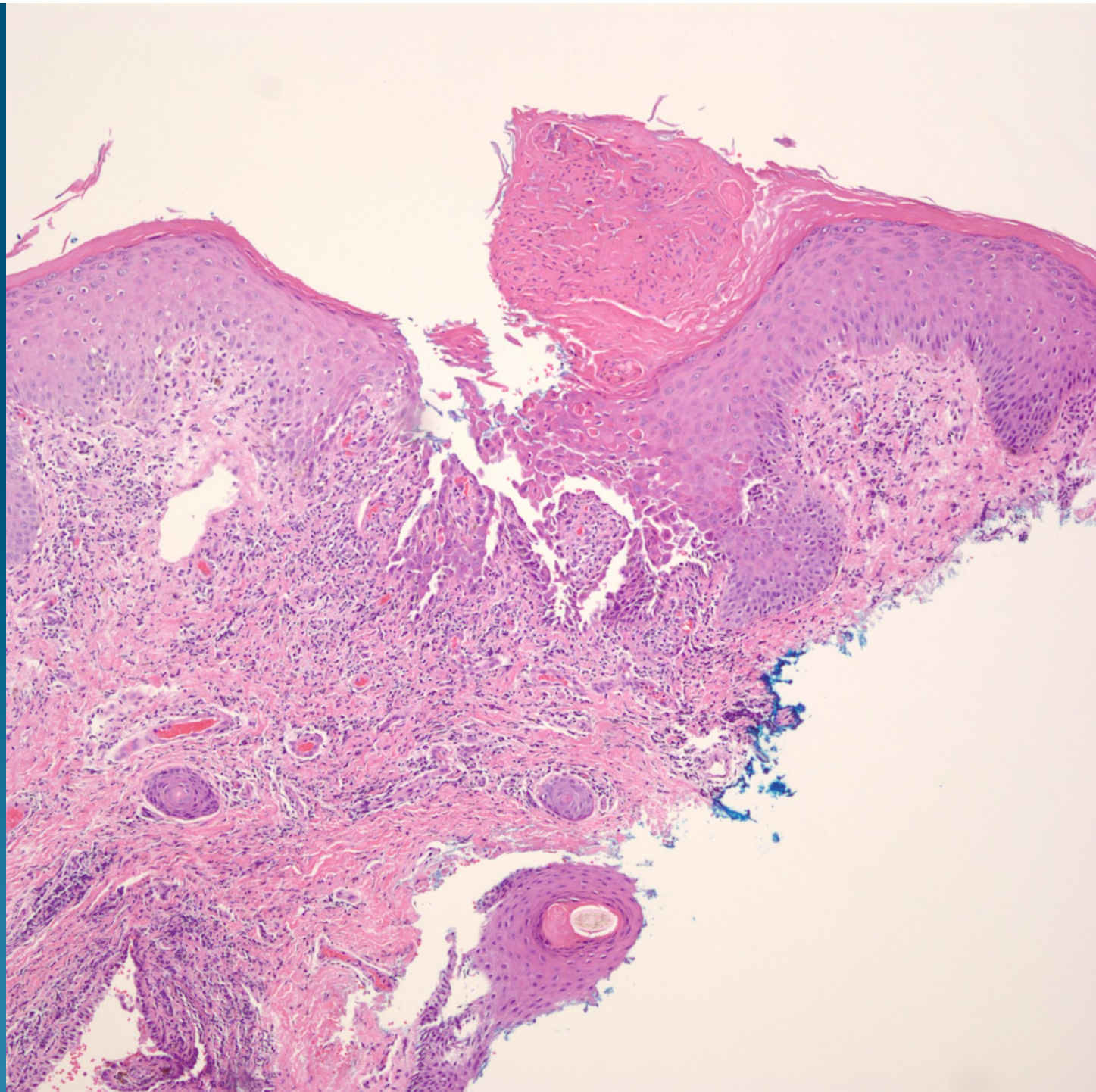
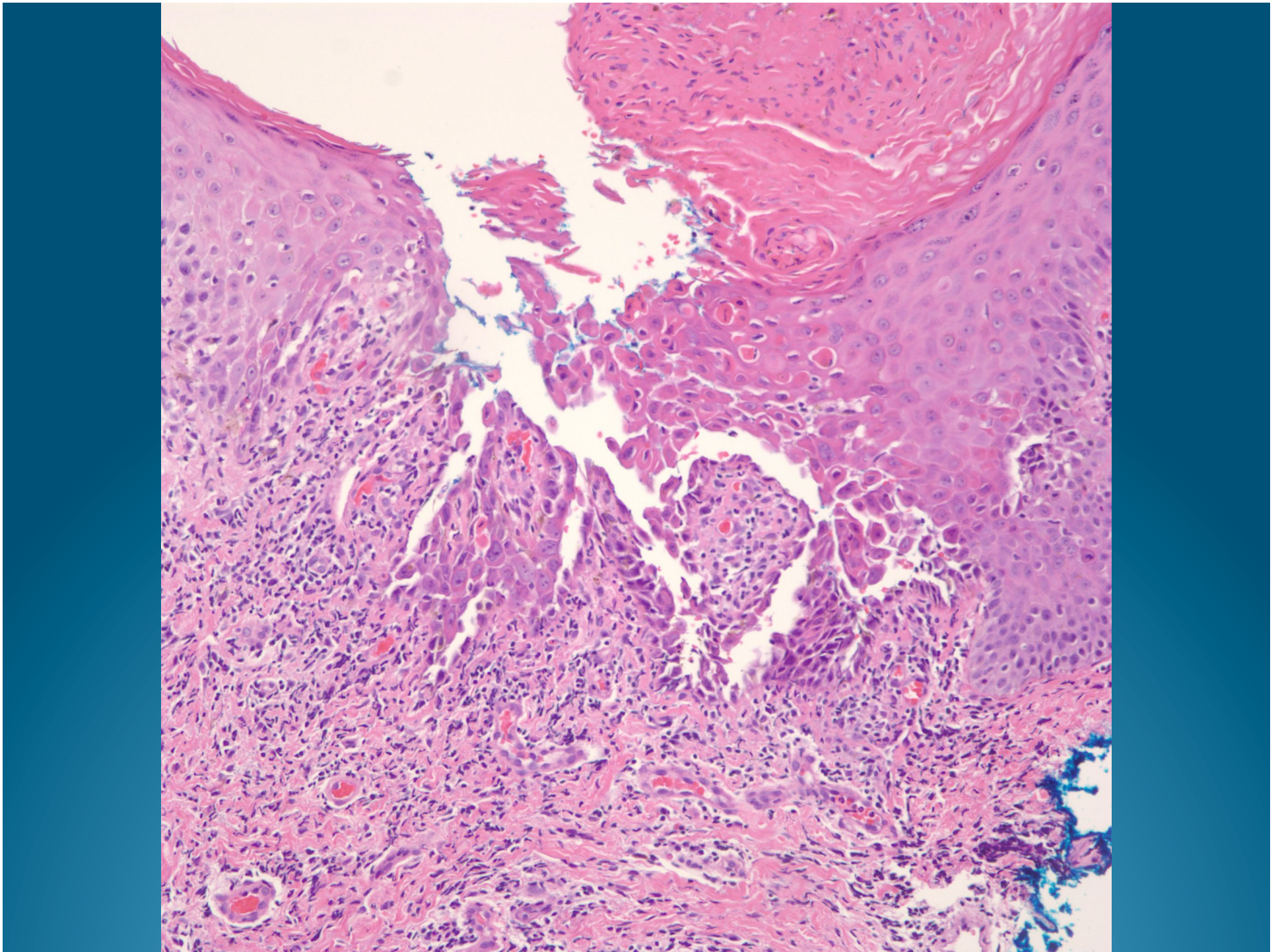
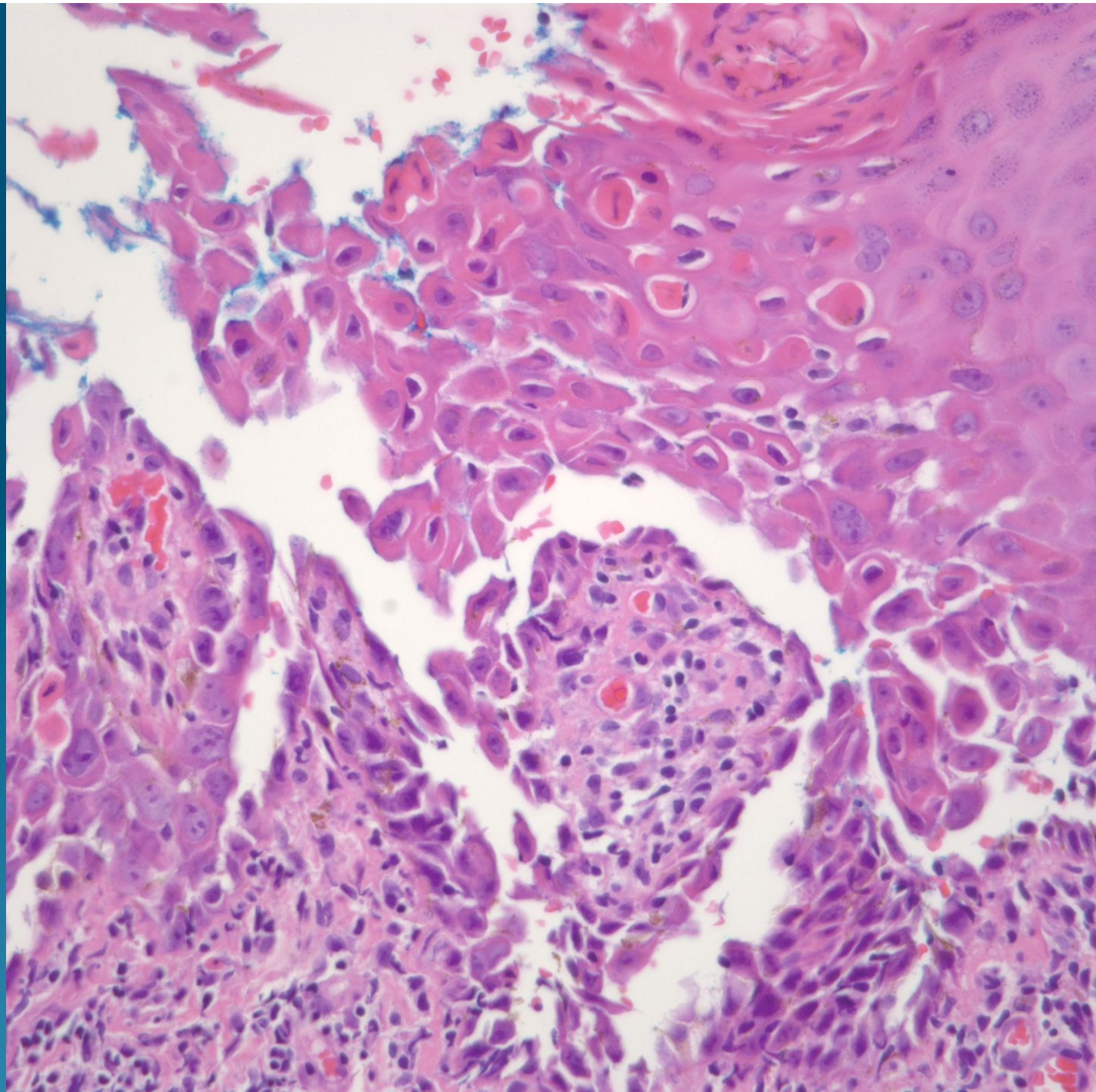










What is the best diagnosis?

- A. Warty Dyskeratoma
- B. Hailey-Hailey disease
- C. Linear IgA disease
- D. Bullous pemphigoid
- E. Porokeratosis

Hailey-Hailey Disease

Hyper-
Plastic
epidermis

Crumbling
“dilapidated”
Brick wall

No cyto-
logic
Atypia of
Keratino-
cytes

Variable
Inflam-
mation

